

Cherry Angioma: Medlineplus Medical Encyclopedia Age and genetics together with hormone modifications and medicine usage and ecological problems create the full image. Regarding half of the grownups ages three decades and older have cherry angiomas on their skin. They are much more usual in older adults, with about 75% of those 75 and older having them. Race, ethnic culture, and sex have not been shown to contribute in enhancing the risk of creating cherry angiomas. There additionally seems a web link between cherry angiomas and age. They usually start to show up when individuals reach thirty years old and appear to raise in size and number with age. Cherry angiomas are also referred to as senescent angiomas or Campbell de Morgan places. Please be aware that this is not a safe and secure e-mail network under HIPAA standards. Do not send any type of individual or personal details unless you are authorized and have actually voluntarily consented to do so. The amount and measurements of angiomas show considerable variation in between different participants of a solitary household. Cherry angiomas are not contagious and you can not "catch" them from anyone. For this treatment, you'll also have a basing pad placed somewhere on your body to ground the remainder of your body from a surge of electrical power. The abrupt advancement of multiple and extensive cherry angiomas is referred to as eruptive cherry angiomas. It is easy to perplex cherry angiomas with crawler angiomas, which also have a trademark red mole. The distinction between both is the unique, reddish expansions that expanded from the red spot of the spider angioma. Their brilliant red shade happens as a result of the dilated blood vessels. Nonetheless, if you discover an abrupt episode of numerous lesions, see a medical professional, as they could be another kind of angioma.

- Individuals should see improvement after each treatment for cherry angioma, although a solitary therapy may be enough to treat smaller angiomas.
- Research has shown that genetic variables may raise a person's chance of creating cherry angiomas.
- However, it is additionally possible a person is unexpectedly obtaining cherry angiomas simply as a result of maturing or genes.

In unusual instances, they might hemorrhage if scraped or hurt, prompting some patients to seek therapy for both visual and sensible reasons. The precise source of red moles is unknown, however there may be a hereditary factor that makes certain people most likely to get them. They've likewise been connected to maternity, exposure to chemicals, specific medical problems, and climate. Cherry angiomas prevail and normally nothing to stress over. Yet if they bleed or transform look, it is necessary to consult with a physician.

Exactly how pricey is it to remove a cherry angioma?

Expense of elimination can vary from \$& #x 24; 200 to & #x 24; 400 for a session. A cluster of them can typically be treated in one session. Cherry angiomas can be gotten rid of using a couple of common methods. It typically only takes one treatment to remove them.

If you believe you might have a clinical emergency situation, promptly call your physician or dial 911. This person info and picture of Orlando Skin Growths, Cherry Angioma, is supplied by John L. Meisenheimer, M.D . A board accredited Dermatologist and skin treatment specialist based in Orlando, Florida. This details is not planned as an alternative for the clinical advice or treatment of a skin specialist or various other physician.

Clinical Conditions

Cherry angiomas are identified by their brilliant red coloration, looking like a droplet of blood or a ruby. They are normally little, commonly no larger than a pencil eraser, and can be level or somewhat elevated. We are

dedicated to giving every one of our individuals with caring, tailored treatment and impressive results. While research is ongoing, the exact root cause of cherry angiomas is currently unknown. A 2020 testimonial discovered that people often tended to like the PDL laser method over others as a result of a decreased possibility of procedure-related discomfort. A medical professional might additionally advise removal if you have one in an area that's quickly bumped, which can bring about normal bleeding. They have a solid correlation with the natural aging process. A skin biopsy specimen was extracted from among the papules on the scalp and stained with hematoxylin and eosin. Distended vessels developed loops and tortuous vessel channels with surrounding vessels (fig. 2).

Related Medlineplus Wellness Topics

These treatments consist of apple cider vinegar, iodine, dandelion root, castor oil, chamomile oil, and clay. The majority of these components will not trigger damages if you water down and use them to your skin. However, there isn't any kind of clinical evidence that they are effective. Prior to utilizing natural remedy for cherry angiomas, you should talk with your doctor. These tiny, brilliant, cherry-red places are noncancerous skin sores-- and they prevail, specifically in people over the age of 40 years. Although they don't disappear on their own, they aren't unsafe, according to the Milton S. Hershey Medical Center. Cherry angiomas are not contagious; they can not be spread out from one person to another. While their specific reason is unknown, some proof suggests a genetic component, as they can run in families. Call our Atlanta Skin specialist today for customized care and solid expertise in skin look after your whole family. If you require much more significant assist with skin issues or another thing that is bothering your skin, we are here to aid. Schedule a visit today with one of our board licensed doctors to get your skin the care it needs so it can reach its maximum, healthiest possibility. Keep reading to see what cherry angiomas look like and learn about your elimination options should you want or require to. They're commonly noncancerous (benign) and not a [Cryosonic](#) reason for concern unless they bleed or change look, which might be a very early indication of skin cancer. Below are some typically asked concerns concerning cherry angiomas. There are a variety of natural remedy that assert to utilize apple cider vinegar, iodine, or tea tree oil to reduce or remove cherry angiomas. Nonetheless, no clinical evidence validates that any of these all-natural services are effective.



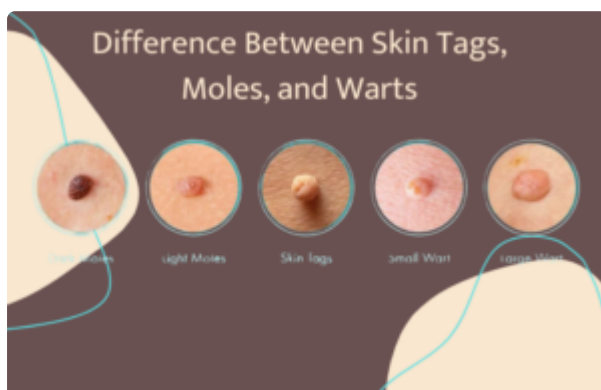

Primary Skin Lesions Chart



MACULE Flat lesion less than 1 cm		
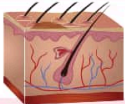

PATCH Flat lesion, more than 1 cm		
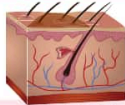

PAPULE Raised lesion, less than 1 cm		
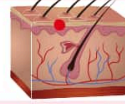

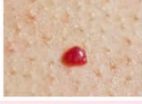

PLAQUE Raised lesion, more than 1 cm		
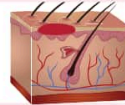

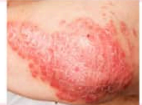

PUSTULE Pus filled lesion, usually less than 1 cm		
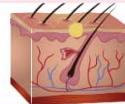

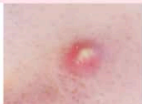

VESICLE Fluid filled lesion, less than 0.5 cm		
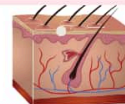

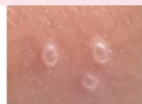

BULLA Fluid filled lesion, more than 0.5 cm		
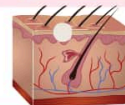

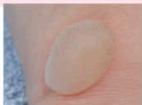

NODULE Firm lesion, more than 1 cm		
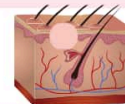

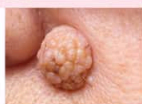

TUMOR Firm lesion, more than 2 cm		
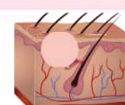

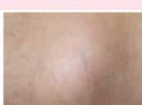

CYST Cavity filled with air, fluid or semisolid material		
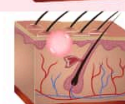

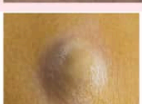

WHEAL Superficial raised lesion		
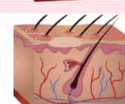

BLOOD SPOTS Bleeding into the skin	